

FIG. 1

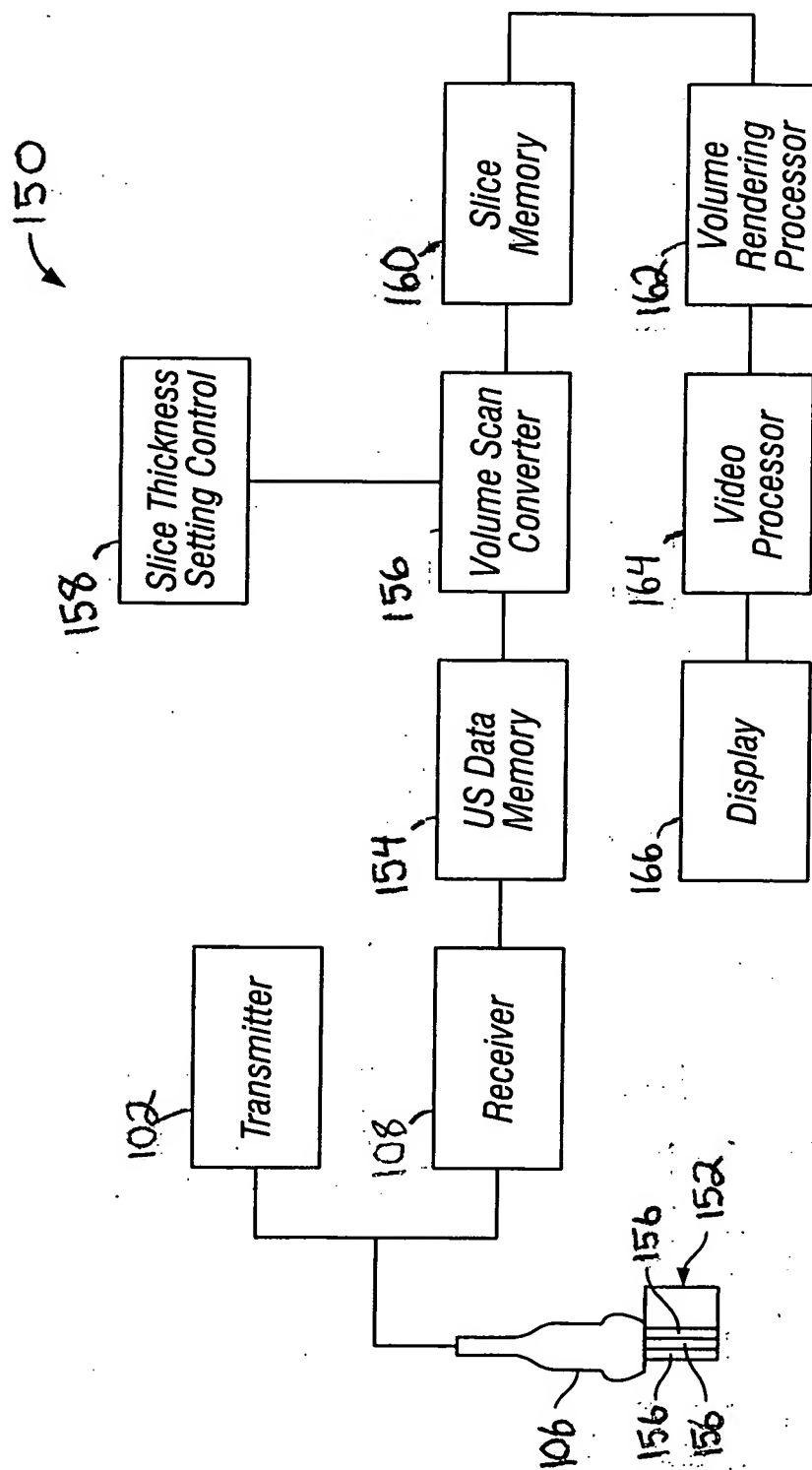

FIG. 2



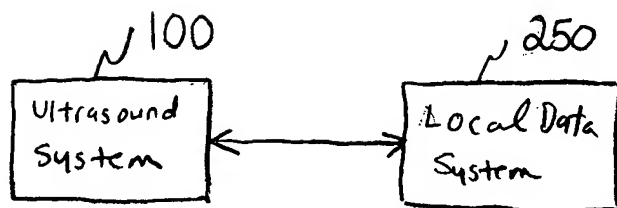

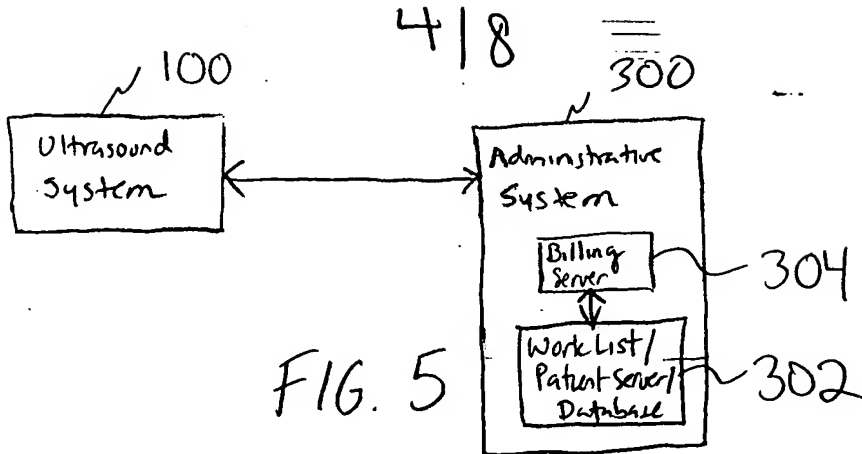

FIG. 5

418

412, 414

416, 420

426

Patient ID: 2314567

Last Name: bing

Birthdate: [ ]

First Name: mr

(middle/initials): [ ]

Age: [ ]

Middle Name: [ ]

Sex: female

Detail: [ ]

Exam Information (Vascular)

Accession #: [ ]

Exam Description: [ ]

Ref. Physician: [ ]

Operator: ADM

Category: VAS

OB: [ ]

EXM: SMP

CARD: PED

New Patient: [ ]

Register: [ ]

Resume Exam: [ ]

New Exam: [ ]

Delete: [ ]

Exit: [ ]

Datatypes: [ ]

Local Archive - Int. HD: [ ]

Image disk Capacity: 17.7 GB

Free space: 2.8 GB

Exam History

Date	Category	Exam Description	Ind. Size	Dist.
08/21/2003	Abdomen		27.0 MB	20031002 02
09/04/2003	Abdomen		23.5 MB	20031002 02
10/05/2003	Vascular		None	

Search: [ ] Exam: [ ] Send To: [ ] Prev: [ ] Next: [ ] Hide: [ ]

10/05/03 9:23:30 AM

470

472

474

476

490

490

490

492

494

496

498

500

502

480

481

410

400

442, 428

F16.6

438

402, 434, 436

518

415

404

424

422

460

462

464

406

430

432

432

408

440



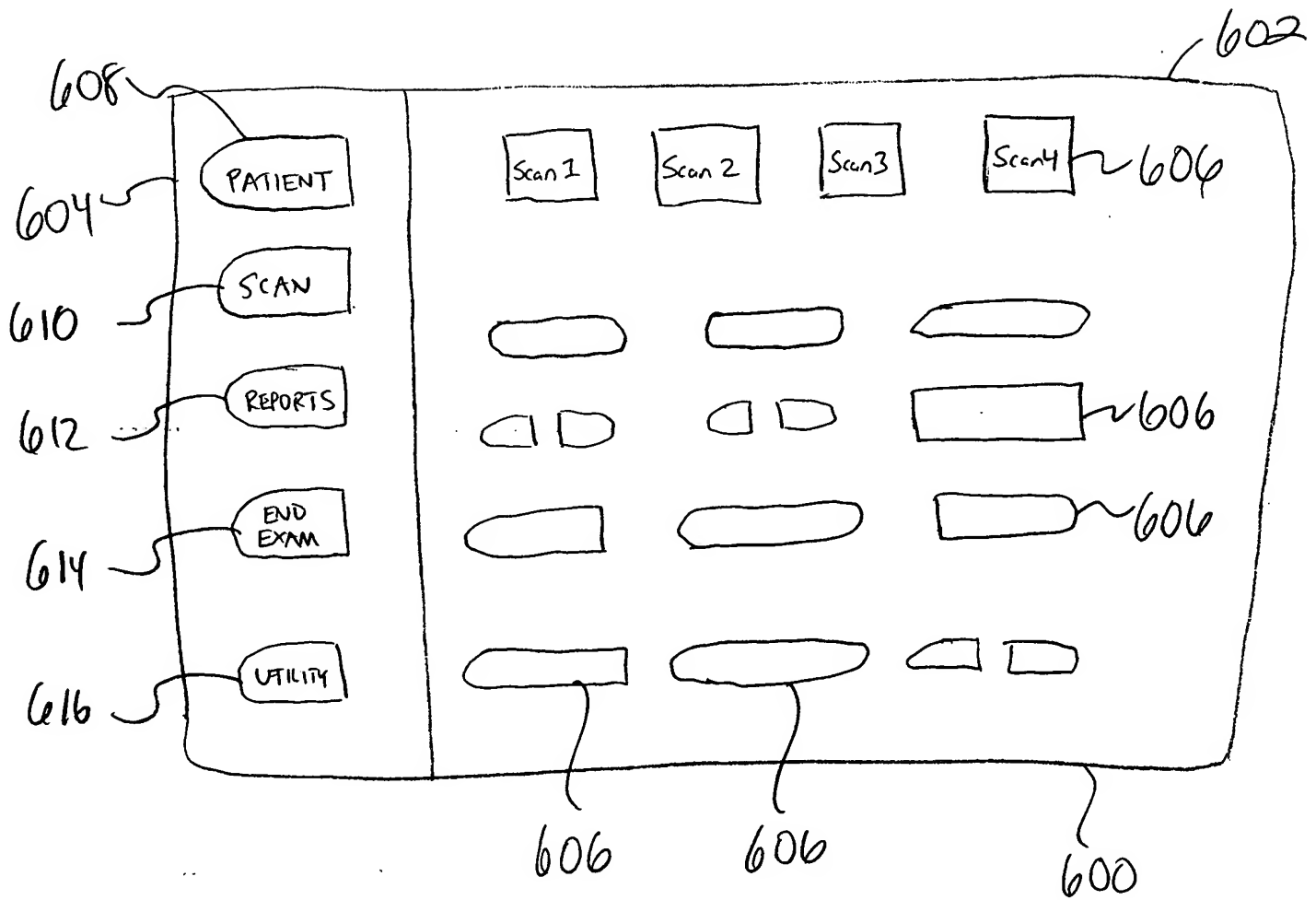

FIG. 8

700

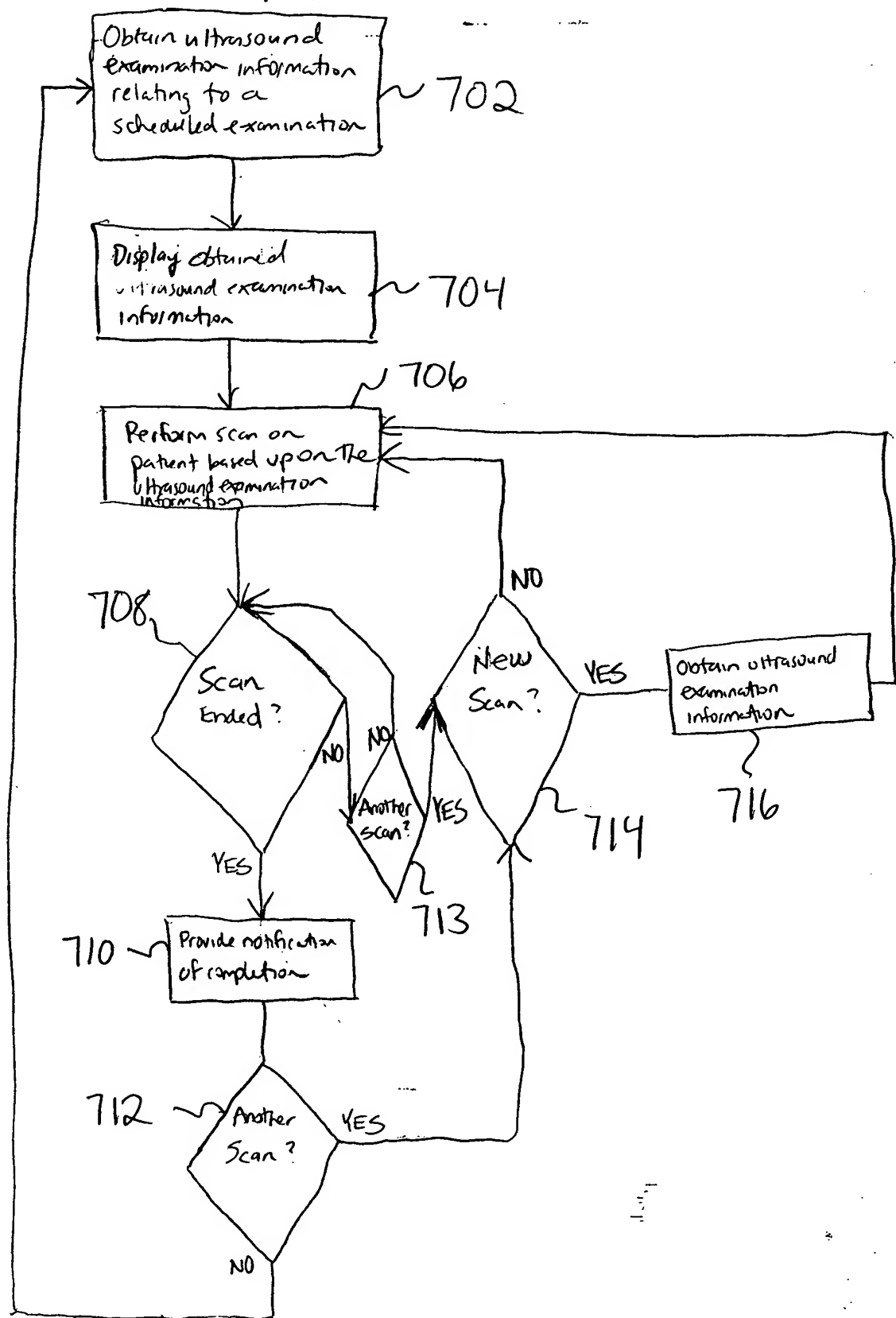

FIG. 9